K KAMESHARI

23/02/2021 16:06:15

65 Years

Female

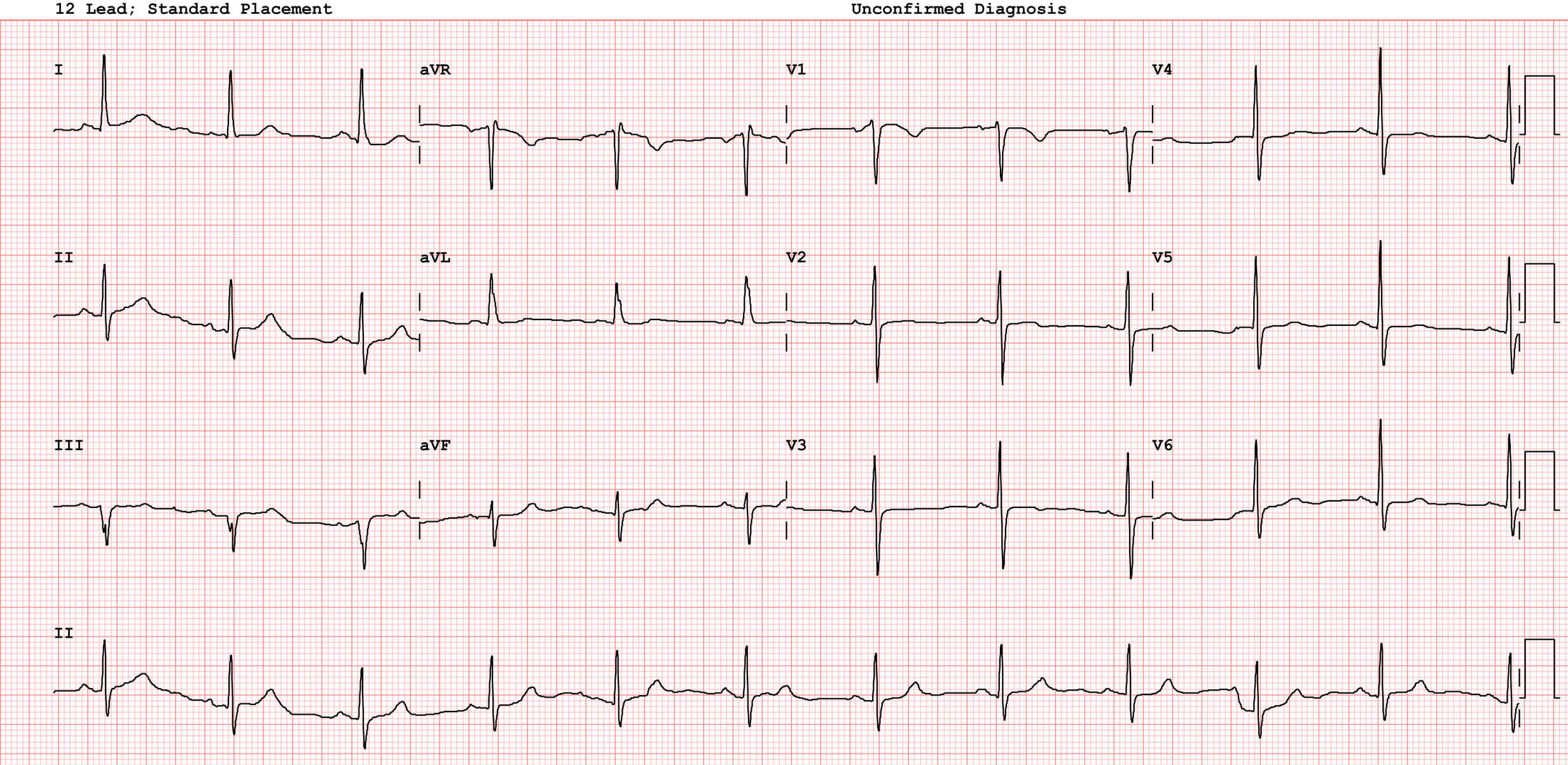
SRINIVASA HEART CENTRE,HNK,WGL.

Rate	69	. SINUS RHYTHM	normal P axis, V-rate 50- 99
RR	870	. LEFT ATRIAL ENLARGEMENT	P, P'>60mS, <-0.15mV V1
PR	148	. BORDERLINE LEFT AXIS DEVIATION	QRS axis (-15,-29)
QRSD	95	. BORDERLINE T ABNORMALITIES, ANTERIOR LEADS	T flat or neg, V2-V4
QT	378		
QTcB	405		
QTcF	396		
--AXIS--			
P	11		
QRS	-16		
T	53		

- ABNORMAL ECG -

12 Lead; Standard Placement

Unconfirmed Diagnosis



Device:

Speed: 25 mm/sec

Limb: 10 mm/mV

Chest: 10.0 mm/mV

F 60~ 0.15-150 Hz

100B CL

P?